



The impacts of cigarette smoking on rat's trachea: A histologic study

Ahed J Alkhatib^{1,2}, Suha Khaiery Ababneh³

¹ Department of Legal Medicine, Toxicology and Forensic Medicine, Jordan University of Science and Technology, Jordan

² Department of Medicine, Critical Care, Philosophy, Academician Secretary and Sociology, International Mariinskaya Academy

³ Department of Biological Sciences, Faculty of Science, The University of Jordan, Amman, Jordan

DOI: <https://doi.org/10.33545/26649063.2021.v3.i1a.9>

Abstract

The present study was conducted to examine the effects of cigarette smoking on trachea. The experimental study was carried out on 16 male albino rats which were randomly assigned into two groups (N=8), control group and smoking group. A digital smoking machine was developed to carry smoking experiment, so that 1 cigarette/rat/day for 30 consecutive days was followed. A further period of one-month non-exposure (cessation) to smoking was followed as a recovery stage from the effects of cigarette and waterpipe smoking. Following each period, histological studies were performed. Results showed that control sections had shown healthy ciliated pseudostratified columnar epithelium, and all other layers normally seen in tracheal tissue. The tracheal mucosa of smoking group was adversely affected; showing an increase in the number of epithelial cells, amalgamation of cilia, presence of inclusion bodies, and heavy lymphocytic infiltration among the epithelial layer was observed. Recovery of cigarette smoking induced some improvements through reducing the level of inflammation and restoring the changes in columnar cells, cilia, and goblet cells with a slight separation in the respiratory epithelium. Taken together, cigarette smoking is associated with adverse health effects on trachea. It was found that in most of changes detected, quitting smoking was essential to revert most changes.

Keywords: cigarette smoking, trachea, inflammation, smoking cessation, goblet cells

Introduction

There are many chemicals which are characterized by being harmful for the human health included in cigarette smoke (Hurbánková, *et al.*, 2012). Cigarette smoke has been categorized as a human carcinogen that makes a health threat for smokers and passive smokers (IARC, 2004) [3]. It has been reported by several studies that the smoke of cigarette as an aerosol which includes two phases containing gases and particles. In general terms, cigarette smoke can be considered as a complicated mixture of oxidants and toxic substances. These studies have identified 4,800 substances to be included in tobacco smoke among which are 69 recognized carcinogens as well as a great number of toxic substances (Witte *et al.*, 2005) [7]. Smoking is thought to mainly affect lungs and participate in inducing several diseases such as respiratory diseases (lung cancer, chronic obstructive pulmonary diseases), cancer of the breast, brain, stomach, leukemia, lymphomas, coronary heart and peripheral vascular diseases, inflammation of the arteries, progressive narrowing of the vascular lumen, risk of developing myocardial infarction, etc., (Witte *et al.*, 2005) [7].

The Trachea is a tube that transports air from the upper respiratory tract to the lower respiratory tract (Rokicki *et al.*, 2016) [5]. The cervical trachea and the thoracic trachea are the two parts of the trachea. The trachea is made up of 15-20 hyaline cartilage rings (Aspinall, *et al.*, 2009) [1]. A layer of pseudostratified columnar epithelium ciliated with goblet cells lines the trachea. Mucins are produced by goblet cells, which are unicellular glands that moisturize and protect the airways. Mucus coats the ciliated cells of the trachea, allowing the cilia to detect inhaled foreign particles and

propel them to the larynx and finally the pharynx, where they are either ingested or ejected as phlegm. Mucociliary clearing is the name given to this mechanism. The ciliated cell has roughly 300 cilia, each with numerous mitochondria beneath them to supply energy. Brush cells, which have multiple microvilli connected to their apical surface, are another type of columnar cell (Young, *et al.*, 2006) [8].

Objectives

The main objective of the present study is to explore the pathologic changes associated with cigarette smoking on rat's trachea.

Methodology

Rats were randomly assigned into two groups (n= 8 per group), group 1 was negative control exposed only to fresh air, group 2 exposed to smoking (red LM cigarettes) as 1 cigarette/rat/day for 30 consecutive days. A further period of one-month non-exposure (cessation) to smoking was followed as a recovery stage from the effects of cigarette and waterpipe smoking. Following each period, histological studies were performed. The groups which were exposed to cigarette smoke were divided as follow:

Group (2): was exposed to red LM cigarette for one month followed by a recovery period for one month.

The Digital Smoking Machine

A digital smoking apparatus was designed that have a special smoking topography, suitable for the exposure of rats to cigarette smoke (Shraideh, *et al.*, 2011) [6]. The smoking machine is composed of the following components as illustrated in (Figure 1). Inhalation chamber made of

Plexiglas (8 mm thick) with the dimensions 30 cm length × 22.5 cm width × 10.5 cm height that can host five rats weighting 100-150 gm.

Each cycle of smoking run lasted for 90 seconds and consisted of the three following steps:

- Continuous withdrawing of cigarette smoke for 30 seconds.
- Washing out of the smoke for 30 seconds, with fresh air.
- Finally, rats were allowed to breath normal fresh air for 30 seconds.



Fig 1: Five Rats Placed In The Digital Smoking Machine and Exposed to The Smoke of 5 Cigarettes

Following recovery from the last exposure to smoking (overnight) animals were sacrificed by ether inhalation and tissues under investigation were dissected (trachea, lung, and ventricle) and washed with normal saline. Tissues were then fixed in 10% formaldehyde for 24 hours. Tissue was then dehydrated in ascending grades of alcohol, cleared with xylene. Dehydration was achieved by passing tissues through a graded series of alcohol followed by two changes of xylene. After infiltration in paraffin wax, tissues were embedded in pure paraffin wax (Avti, *et al.*, 2006).

Thin sections 5µm thick were obtained by microtome (Spencer 50). Finally, sections were mounted on glass slides and stained with hematoxylin and eosin. Sections were examined and photographed using Zeiss photomicroscope1. Photomicrographs were taken using Moticam 2300 digital camera/3.0Megapixels.

Results

As seen in figure (2), control sections had shown healthy ciliated pseudostratified columnar epithelium, and all other layers normally seen in tracheal tissue.

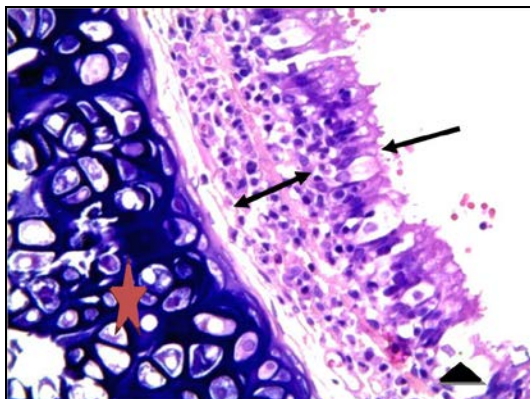

Fig 2: Normal tracheal tissue. Cilia (arrow) and goblet cell (triangle). Hyaline cartilage (star). Lamina propria (arrow with two heads). H&E stain. 400X

Cigarette Smoke-Exposed and After Cessation Period Groups

The tracheal mucosa of this group was adversely affected; showing an increase in the number of epithelial cells, amalgamation of cilia, presence of inclusion bodies, heavy lymphocytic infiltration among the epithelial layer was observed and partially induced some structural changes in columnar cells, and goblet cells. Inflammatory conditions were observed through the infiltration of PMNL (Figure 3). After the cessation period. However, lymphocytic infiltration was still present compared to (Figure 3), recovery of cigarette smoking induced some improvements through reducing the level of inflammation and restoring the changes in columnar cells, cilia, and goblet cells with a slight separation in the respiratory epithelium, together with much less amalgamation of cilia were observed (Figure 4)

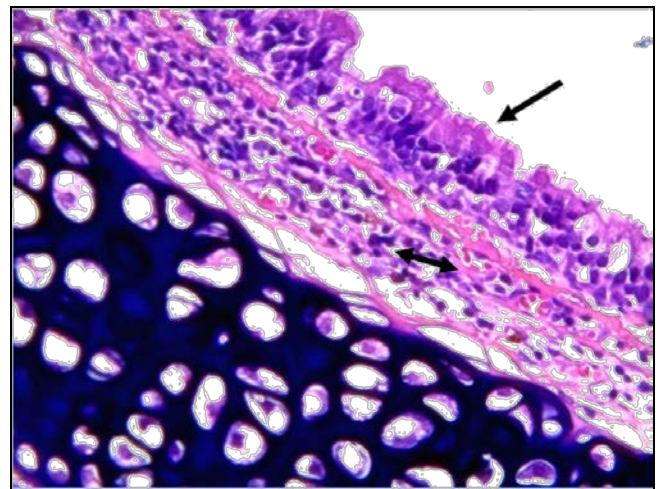

Fig 3: Tracheal tissue from Rat exposed to cigarette smoke. Infiltration of lamina propria with lymphocytes (arrow with two heads). And partially disrupted cilia (arrow). H&E stain. 400X.

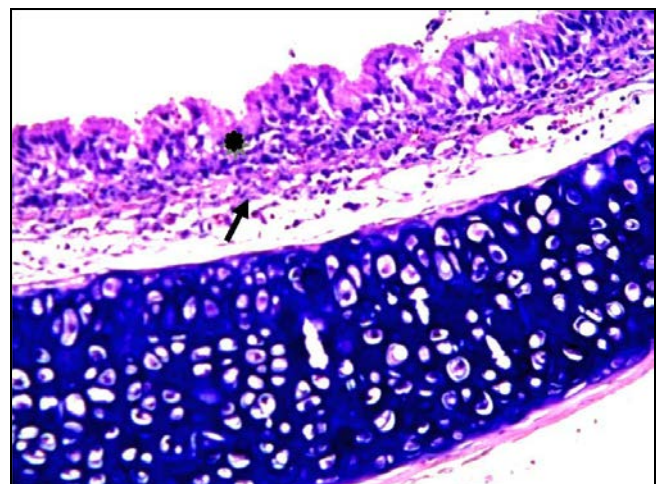

Fig 4: Tracheal tissue of rat after cessation of cigarette smoke. Black arrow indicates infiltration with lymphatic cells. H&E stain. 400X.

Discussion

The exposure to smoking has been associated with adverse mucosal effects in the trachea. These changes included proliferation of epithelial cells, amalgamation of cilia, presence of inclusion bodies, and lymphocytic infiltration within the epithelial layers. structural Changes in columnar cells were also observed as well as in goblet cells.

Following smoking cessation most of changes were reversible. These findings are consistent with other studies. In his study, Liao, *et al.* (2015) ^[4] showed that passive exposure to cigarette smoking in rats induced inflammatory conditions in trachea. The study of Shraideh, *et al.* (2011) ^[6] reported similar findings in which the exposure of albino rats for 3 months to cigarette smoke induced drastic histological changes in the tracheal epithelium such as epithelial cells proliferation, disruption of cilia, and presence of inclusion bodies.

Conclusions

Cigarette smoking is associated with adverse health effects. Smoking effects were histologically studied on trachea. It was found that in most of changes detected, quitting smoking was essential to revert most changes.

References

1. Aspinall V, Capello M, Japery A. Text Book of Introduction to Veterinary Anatomy and Physiology. 2nd edition. Butter Worth Heinman. Elsevier. London, 2009, 90-96.
2. Hurbankova M, Silvia C, Milan B, Sona W, Stefania M. The Influence of Cigarette Smoke on the Selected Bronchoalveolar Cells in Experiment. Cent Eur J Public Health, 2005;20:54-57.
3. IARC Working Group on the Evaluation of Carcinogenic Risks to Humans. Tobacco Smoke and Involuntary Smoking. IARC Monogr Eval Carcinog Risks Hum, 2004;83:1-1438.
4. Liao SX, Ding T, Rao XM, Sun DS, Sun PP, Wang YJ, *et al.* Cigarette smoke affects dendritic cell maturation in the small airways of patients with chronic obstructive pulmonary disease. *Mol Med Rep*, 2015;11:219-225. [PMC free article] [PubMed] [Google Scholar]
5. Rokicki W, Rokicki M, Wojtacha J, Dżeljić A. The role and importance of club cells (Clara cells) in the pathogenesis of some respiratory diseases. *Kardiochir Torakochirurgia Pol*, 2016;13(1):26-30.
6. Shraideh ZA, Najjar H. Histological Changes in Tissues of Trachea and Lung Alveoli of Albino Rats Exposed to the Smoke of Two Types of Narghile Tobacco Products. *Jordan J of Biol Sci*, 2011;4:149-156.
7. Witte DR, Westerink J, De Koning EJ, Van Der Graaf Y, Grobbee ML, Bots ML. Is the Association Between Flow-Mediated Dilation and Cardiovascular Risk Limited to Low-Risk Populations?. *J Am Coll Cardiol*, 2005;45:1987-1993.
8. Young B, Lowe J, Stevens A, Heath J. Functional Histology. 5th edition. Elsevier, Philadelphia, USA, 2006.